

Using contrast MRI after a heart attack could increase survival

11 May 2021

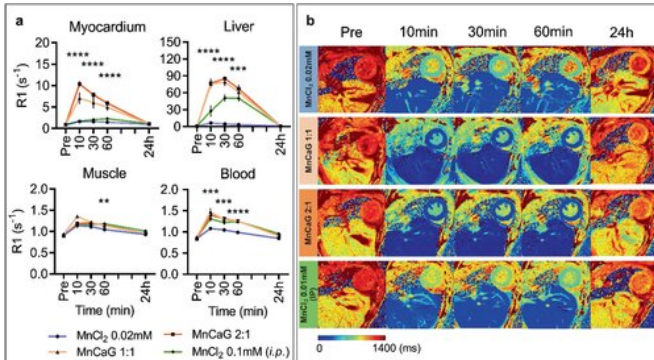

Figure 2 Time course of manganese uptake in control mice. a) R1 values (mean \pm SEM) in myocardium, liver, muscle, and blood at baseline, 10, 30, 60 min and 24 h post injection of 1) 0.02 mM MnCl₂ i.v. (n = 6); 2) 0.1 mM MnCl₂ + 0.1 mM CaG i.v. [MnCaG1:1] (n = 5); 3) 0.1 mM MnCl₂ + 0.05 mM CaG i.v. [MnCaG2:1] (n = 5); or 4) 0.1 mM MnCl₂ i.p. (n = 5). Data were analyzed by one-way ANOVA. Myocardium 10, 30, and 60 min (****p

APA citation: Using contrast MRI after a heart attack could increase survival (2021, May 11) retrieved 14 May 2021 from <https://medicalxpress.com/news/2021-05-contrast-mri-heart-survival.html>

This document is subject to copyright. Apart from any fair dealing for the purpose of private study or research, no part may be reproduced without the written permission. The content is provided for information purposes only.